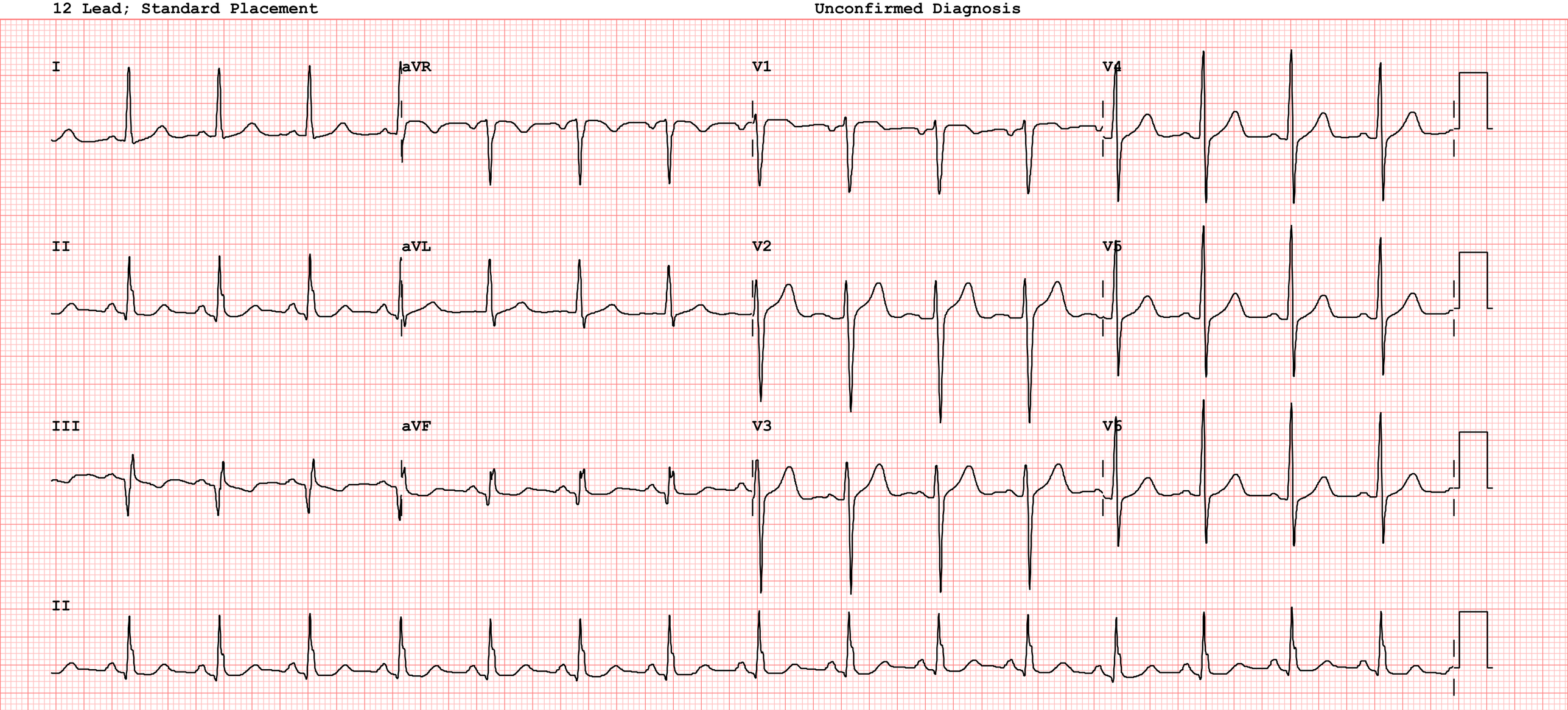
KOLAMPALLY RAJU 09/12/2020 17:17:52

36 Years Male SRINIVASA HEART CENTRE,HNK,WGL.

Rate	94	. SINUS RHYTHM	normal P axis, V-rate 50- 99
RR	638	. PROBABLE LEFT ATRIAL ENLARGEMENT	P >50mS, <-0.10mV V1
PR	141		
QRSD	87		
QT	361		
QTcB	452		
QTcF	419		
--AXIS--			
P	60		
QRS	23		
T	9		

- BORDERLINE ECG -

12 Lead; Standard Placement Unconfirmed Diagnosis



Device: Speed: 25 mm/sec Limb: 10 mm/mV Chest: 10.0 mm/mV F 60~ 0.15-150 Hz 100B CL P?